Anesthesiology 1999; 91:1807-15 © 1999 American Society of Anesthesiologists, Inc. Lippincott Williams & Wilkins, Inc.

# Intestinal Luminal Microdialysis

## A New Approach to Assess Gut Mucosal Ischemia

Jyrki J. Tenhunen, M.D.,\*† Hannu Kosunen, M.Sc.(Pharm.),† Esko Alhava, M.D., Ph.D.,‡ Leena Tuomisto, M.D., Ph.D.,§ Jukka A. Takala, M.D., Ph.D.∥

*Background:* The authors developed a microdialysis method for sampling lactate from the gut lumen to evaluate the metabolic state of the intestinal mucosa. The aim of the study was to evaluate the method *in vivo* during nonischemic systemic hyperlactatemia and gut ischemia.

*Metbods:* Microdialysis capillaries were inserted in the lumen of jejunum, in the jejunal wall, and in the mesenteric artery and vein in anesthetized, normoventilated pigs. In the first experiment, infusion of lactate was used to clamp the arterial blood lactate at 5 mM and 10 mM (n = 6). In the second experiment, 90 min of intestinal ischemia was induced by total (n = 6) or partial (n = 6) occlusion of the superior mesenteric artery followed by 60 min of reperfusion. Sham-operated animals were used as controls (n = 6).

*Results:* Gut luminal lactate increased only slightly during the nonischemic hyperlactatemia: from a median baseline value of 0.10 (range, 0.06–0.28) to 0.50 (range, 0.15–1.18) and 0.86 (range, 0.35–2.05) mM. Total occlusion of superior mesenteric artery increased luminal lactate from a median of 0.09 (range, 0.06–0.17) to 2.37 (range, 1.29–2.98) and further up to 3.80 (range, 2.55–6.75) mM during reperfusion. Partial occlusion of superior mesenteric artery increase from a median of 0.09 (range, 0.06–0.51) to 1.66 (range, 0.07–3.97) mM. Gut

\* Critical Care Research Program, Department of Anesthesiology and Intensive Care, Kuopio University Hospital.

† Department of Pharmacology and Toxicology, University of Kuopio.

‡ Professor, Department of Surgery, Kuopio University Hospital.

§ Professor of Pharmacology, Department of Pharmacology and Toxicology, University of Kuopio.

|| Professor of Anesthesiology, Critical Care Research Program, Department of Anesthesiology and Intensive Care, Kuopio University Hospital.

Received from the Critical Care Research Program, Departments of Anesthesiology and Intensive Care and Surgery, Kuopio University Hospital, and the Department of Pharmacology and Toxicology, University of Kuopio, Kuopio, Finland. Submitted for publication February 16, 1999. Accepted for publication June 29, 1999. Supported by research funds from Kuopio University Hospital, Kuopio, Finland.

Address reprint requests to Dr. Takala: Department of Anesthesiology and Intensive Care, Kuopio University Hospital, PO Box 1777, FIN-70211 Kuopio, Finland. Address electronic mail to: jukka.takala@kuh.fi wall microdialysate lactate in deep and superficial layers followed the arterial and mesenteric vein microdialysate lactate.

*Conclusions:* Luminal lactate concentration, as measured by microdialysis, increases substantially during gut ischemia but does not respond to systemic hyperlactatemia *per se*. In contrast, gut wall microdialysis cannot distinguish between gut ischemia and systemic hyperlactatemia. Gut luminal microdialysis provides a method for the assessment of intestinal ischemia with a potential for clinical application. (Key words: Gastric tonometry; lactic acid; sodium lactate; splanchnic circulation.)

LOW systemic blood flow and hypovolemia induce vasoconstriction in the splanchnic circulation.<sup>1,2</sup> Reduced splanchnic tissue perfusion may contribute to subsequent development of multiple organ dysfunction.<sup>3,4</sup> At the microcirculatory level, the apical part of the intestinal villi have low oxygen partial pressure<sup>5</sup> because of countercurrent exchange of oxygen along the villous vessels,<sup>6,7</sup> plasma skimming,<sup>8</sup> and high metabolic activity of intestinal epithelial cells. These perfusion characteristics make the intestinal mucosa susceptible to ischemia. Monitoring of the adequacy of gut perfusion in the clinical setting is difficult. The only clinically available method so far is the assessment of gastric mucosal carbon dioxide partial pressure (P<sub>CO</sub>) by gastrointestinal tonometry, which provides a surrogate marker for the balance between local perfusion and metabolism.<sup>9,10</sup> Results obtained with gastrointestinal tonometry remain controversial. For example, perioperative gastric mucosal acidosis may be prevented by hemodynamic management,11 whereas postoperative attempts to improve splanchnic perfusion may paradoxically worsen the mucosal acidosis despite increased splanchnic blood flow.<sup>12-14</sup> In addition, intestinal tissue acidosis has been observed in the presence of either preserved<sup>15,16</sup> or decreased<sup>17</sup> tissue oxygen partial pressure. Thus, additional markers of the adequacy of regional blood flow and regional metabolism are warranted.

Intestinal mucosal ischemia, presumably first affecting the tips of villi,<sup>5</sup> may lead to increased lactate spill into

## TENHUNEN ET AL.

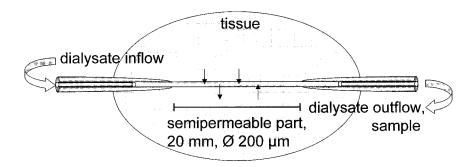

Fig. 1. The structure of the microdialysis capillary. The diffusion of the molecules into dialysate occurs through the semipermeable part of the capillary (arrows).

the lumen of the intestine. Therefore, measurement of the luminal lactate might provide an indicator of the adequacy of gut perfusion or the onset of ischemia.

We developed a microdialysis-based method for intestinal luminal lactate sampling. The aim of the study was to evaluate the method in nonischemic systemic hyperlactatemia and during intestinal ischemia.

## Material and Methods

The experimental protocol was approved by the Institutional Animal Care and Use Committee of the University of Kuopio. Female domestic pigs (n = 24; median body weight, 27 kg; range, 24-37 kg) were allocated into two experiments: experiment 1, lactate clamp (nonischemic systemic hyperlactatemia); and experiment 2, gut ischemia. The animals were fasted overnight with free access to water, premedicated with intramuscular azaperone and atropine, and anesthetized with intravenous thiopental. Thiopental was infused continuously at 5 mg  $\cdot$  kg<sup>-1</sup>  $\cdot$  h<sup>-1</sup> to maintain anesthesia, and bolus injections (50 mg in 1-2 min) were added as necessary.

The trachea was intubated, and the animals were mechanically ventilated (Servo Ventilator 900; Siemens Elema AB, Solna, Sweden) with a constant tidal volume of 10 ml/kg and a fraction of inspired oxygen of 0.30. A 7.5-French flow-directed pulmonary artery catheter (Arrow; Arrow International Inc., Reading, PA) was inserted via the right internal jugular vein, and the right carotid artery was cannulated (single-lumen central venous catheter; Arrow) for hemodynamic measurements and blood sampling. The femoral artery was cannulated (singlelumen central venous catheter; Arrow) for blood sampling (experiment 1 only, nonischemic hyperlactatemia). Ventilation was adjusted to maintain arterial  $P_{CO_2}$  at 33.75-41.25 mmHg, based on arterial blood gas analysis and continuous monitoring of the end-tidal carbon dioxide. Infusions of Ringer's acetate (Ringersteril;

Orion-Medipolar, Oulu, Finland) and hydroxyethyl starch (Plasmafusin; Kabi-Pharmacia, Uppsala, Sweden) were given to maintain pulmonary artery occlusion pressure at 6–8 mmHg until return to baseline measurements. Thereafter, 0.9% saline was infused at 5 ml  $\cdot$  kg<sup>-1</sup>  $\cdot$  h<sup>-1</sup>. The core temperature was maintained constant using external heating when necessary.

Microdialysis capillaries for intraluminal, gut wall, and intravascular lactate sampling were designed and manufactured in our laboratory.<sup>18</sup> Capillary membrane of polysulfone with 60,000-d pore size was used (Fresenius; Fresenius AG, Bad Homburg, Germany). The inner diameter of the capillary was 200  $\mu$ m. A wire with a diameter of 89  $\mu$ m was placed inside the capillary. The length of the semipermeable part of the capillary was 2 cm, with a volume of 0.5  $\mu$ l (fig. 1). The outflow tubing had an inner diameter of 0.134 mm (PTFE transparent; BOC Ohmeda, Espoo, Finland) with total length of 100 cm from the capillary to the sample tube. The time delay from the capillary to the sample tube was 7 min. When the microdialysate flow rate was adjusted to 2 µl/min with microdialysis pumps (Carnagie Medicine, Stockholm, Sweden), the transit time was 15 s/U of dialysate for the semipermeable part of the capillary. Each sample was collected over 30 min. The tubes were kept in ice. *In vitro* recovery was tested in body temperature (37°C) for three capillaries in 0.5 mm, 5 mm, and 10 mm concentrations of sodium lactate in Ringer's acetate (Ringersteril). The dialysate flow rate was 2  $\mu$ l/min.

A median laparotomy was performed. The mesenteric and the portal veins were cannulated *via* distal mesenteric veins with a single-lumen central venous catheter (Arrow). Microdialysis capillaries were inserted into the mesenteric vein and artery (mesenteric artery only in experiment 1): an 18-gauge needle was guided in and out of the vessel, and the capillary was pulled inside the vessel. In the jejunal wall, both the serosal (deeper layer) and the mucosal side (superficial layer) were assessed; in Downloaded from http://asa2

the serosal approach, an 18-gauge needle was guided in visual control under the serosa and guided out from the tissue, after which the capillary was pulled into tissue. A blunt-headed metal instrument was first pushed through the jejunal wall for the mucosal approach. The tip was mounted against the mucosa, and with gentle compression against the wall, the instrument was guided inside the tissue 2.5-3 cm. The tip was then pushed out of the wall, and the microdialysis capillary was pulled inside the channel. A needle was pushed in and out the jejunal wall, and a capillary was guided inside the lumen of jejunum for the luminal approach. All of the capillaries were fixed with sutures. A gastrointestinal tonometer (Tonometrics Inc., Hopkinton, MA) was placed into the jejunum through an antimesenteric incision 80 cm distally from duodenum. The placement of the microdialysis capillaries in the jejunal wall was confirmed both macroscopically after each experiment and by histologic preparations.

#### Experiment 1: Lactate Clamp

After the surgical procedures, the animals were allowed to stabilize for 90 min. After the first 60 min, one 30-min baseline microdialysate lactate sample was collected from each capillary (luminal, superficial, and deeper layer of the gut wall, mesenteric vein, and mesenteric artery). A continuous intravenous infusion of sodium lactate at 4 mmol  $\cdot$  kg<sup>-1</sup>  $\cdot$  h<sup>-1</sup> was started after a priming dose of 6 mmol/kg. The infusion rate was adjusted according to whole-blood lactate measurements taken every 5 min to obtain a steady-state level for two 90-min steps with target values of 5 mm and 10 mm. Two-milliliter samples were drawn and injected immediately into 2-ml tubes (Trisodium-citrate with citric acid and NaF-EDTA, Venoject; Terumo Europe N.V., Leuven, Belgium). The whole-blood lactate was measured within 5 min from sampling (YSI 2300 Stat Plus; Yellow Springs Instruments, Inc., Yellow Springs, OH).

A second bolus of sodium lactate was given after 90 min (12 mmol/kg), and the infusion rate was increased to obtain the higher arterial whole-blood lactate level.

#### Experiment 2: Gut Ischemia-Reperfusion

The pigs were instrumented as in experiment 1 with the exception that the mesenteric arterial microdialysis capillary was not implanted. In addition, the superior mesenteric artery was exposed, and a mechanical occluder and ultrasound flow probe (Transonic Systems Inc., Ithaca, NY) were placed around the vessel. Superior mesenteric artery blood flow was recorded contin-

	Baseline	Lactate Clamp						Р
Time (min) Lactate infusion (mmol $\cdot$ kg <sup>-1</sup> $\cdot$ h <sup>-1</sup> ) CV% of arterial whole blood lactate (%) Arterial whole blood lactate (mm) Arterial microdialysis lactate (mm) Luminal microdialysis lactate (mm) Gut wall lactate, superficial (mm) Gut wall lactate, evenous lactate (mm) Mesenteric venous lactate (mm) Tonometric-arterial P <sub>co2</sub> gap (mmHg)	0-30 — — — — — — — — — — — — — — — — — — —	0–30 3.96 (3.80–4.12) 8.1 (4.7–16.5) 4.73 (3.92–5.22) 4.96 (4.43–5.33) 0.27 (1.3–0.80) 2.44 (1.81–3.24)* 2.53 (2.28–4.19)* 9.7 (8.7–10.4)*	31-60 3.47 (3.41-3.69) 4.4 (2.9-8.7) 5.22 (4.40-5.80) 5.60 (4.72-6.40) 5.60 (4.72-6.40) 2.84 (1.90-3.73) 3.34 (2.44-3.79) 3.20 (2.51-4.62) 9.4 (7.9-9.9)	$\begin{array}{c} 61-90\\ 3.12\ (3.09-3.21)\\ 3.7\ (1.4-14.7)\\ 5.18\ (4.40-6.00)\\ 5.69\ (4.68-6.15)\\ 5.69\ (4.68-6.15)\\ 5.69\ (4.68-6.15)\\ 5.69\ (1.5-1-1.18)\\ 3.80\ (2.36-4.08)\\ 3.80\ (2.36-4.21)\\ 2.98\ (2.51-4.44)\\ 9.6\ (6.8-10.7)\end{array}$	$\begin{array}{c} 91-120\\ 5.82 \left( 5.70-6.01 \right)\\ 7.4 \left( 2.7-22.4 \right)\\ 9.65 \left( 8.17-10.3 \right)\\ 10.2 \left( 8.3-10.7 \right)\\ 0.025 \left( 1.54 \right)\\ 0.42 \left( 2.56-5.63 \right)\\ 5.77 \left( 3.23-6.60 \right)\\ 4.84 \left( 3.91-8.41 \right)\\ 10.5 \left( 8.8-11.3 \right)\end{array}$	121-150 5.99 (5.93-6.24) 3.9 (1.9-10.7) 10.7 (9.33-11.5) 10.9 (9.71-11.5) 0.30 (0.32-1.39) 4.50 (2.93-6.15) 6.41 (3.64-7.11) 5.30 (4.77-9.12) 10.6 (9.1-11.5)	$\begin{array}{c} 151-180\\ 5.74(5.56-5.87)\\ 3.5(2.0-14.7)\\ 11.2(10.1-12.3)\\ 11.6(10.35-2.05)\\ 0.86(3.35-2.05)\\ 0.86(3.35-2.05)\\ 6.36(4.38-6.93)\\ 6.36(4.38-6.93)\\ 6.36(4.38-6.93)\\ 6.36(4.38-6.93)\\ 111.6(9.1-10.0)\\ 111.6(9.1-10.0)\end{array}$	<pre></pre>

Table 1. Characteristics of the Lactate Clamp: Experiment 1

analysis with the Wilcoxon test, P < 0.05from six consecutive individual whole blood lactate concentrations test and post hoc tested with the Friedman was group significance of changes within the = coefficient of variation calculated Statistical %VC

#### TENHUNEN ET AL.

uously at a frequency of 1 Hz (T101, Transonic Systems Inc.) and stored (Flowtrace, version 2.317, Transonic Systems Inc.). The average of 10 consecutive flow values was calculated to give the flow signal per 10 s. A median of six consecutive values was then calculated to give the flow signal per each minute during the experiment.

During the 90 min of stabilization, one baseline sampling of microdialysate lactate was performed over the last 30 min. After stabilization, animals were randomized into three groups: total occlusion of superior mesenteric artery (n = 6), partial occlusion of superior mesenteric artery ( $3 \text{ ml} \cdot \text{kg}^{-1} \cdot \text{min}^{-1}$  flow; n = 6), and control (n =6). The gut ischemia consisted of 90 min of total or partial superior mesenteric artery occlusion followed by 60 min of reperfusion. Total occlusion of the superior mesenteric artery was performed immediately after baseline samples and measurements were taken. Partial occlusion was achieved within 5 min of adjusting the flow. In the control group, the occluder was kept in place for the same period of time without occluding the superior mesenteric artery.

In both experiments, systemic and pulmonary pressures were monitored continuously (AS/3, Datex-Engström, Instrumentarium Corporation, Helsinki, Finland). Pulmonary capillary wedge pressure and cardiac output were measured every 15 min. Cardiac output was measured in duplicate by thermodilution using 10-ml injections of 0.9% saline at room temperature. The dilution curve was evaluated for each measurement, and up to 10% difference between the consecutive measurements was accepted. The hemodynamic data were stored and computer processed. Every 30 min, mean arterial pressure was calculated as the mean of three consecutive 1-min values. Each 1-min value represents the median of six measurements taken at 10-s intervals.

Jejunal mucosal  $P_{CO_2}$  was measured using saline tonometry (Tonometrics Inc.) and 30 min of equilibration. The values were corrected for the equilibration time. The  $P_{CO_2}$  of the saline sample and the corresponding arterial blood sample were measured using a clinical blood gas analyzer (ABL 520 radiometer, Copenhagen, Denmark), and the gut mucosal arterial  $P_{CO_2}$  gradient was calculated.<sup>9,19</sup>

#### Statistical Analysis

Results are expressed as median and range unless otherwise indicated. The coefficient of variation for the six consecutive arterial whole-blood lactate values at each blood lactate level was calculated to describe the stability of the clamp. Each of the two different steps of the

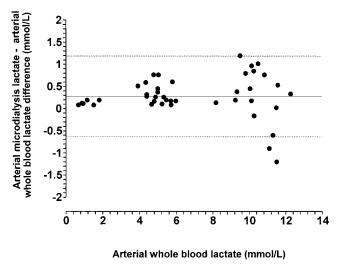

Fig. 2. Individual arterial microdialysis lactate– arterial wholeblood lactate differences *vs.* corresponding arterial wholeblood lactate at each time point. Mean difference  $\pm$  2 SD is presented as continuous and dashed lines, respectively.

clamp lasted 90 min. Thus, three coefficients of variation were calculated for each step.

The agreement between arterial microdialysate lactate and the mean arterial whole-blood lactate corresponding to the 30-min microdialysis lactate sampling period was evaluated according to Bland and Altman.<sup>20</sup> The mean difference of the two methods represents the bias of the microdialysis lactate measurement. The limits of agreement were calculated as  $\pm 2$  SD of the difference of the two methods. The upper normal limit of the intestinal luminal microdialysis lactate was calculated as mean + 2 SD of the intestinal luminal microdialysis lactate during the baseline sampling. The upper normal limit of the arterial lactate and tonometric-arterial P<sub>CO2</sub> gradient were calculated as mean + 2 SD at baseline. The *in vitro* recovery was calculated as percentage of concentration in dialysate *versus* surrounding fluid.

The statistical analysis was performed with the SPSS PC+ software package (version 5.0; SPSS Inc., Chicago, IL). The significance of the differences within the groups was tested with nonparametric Friedman's test. Wilcoxon's signed rank test was used for *post hoc* analysis if there were statistically significant changes within the group. Comparison to baseline was repeated only until the first significant difference was noted. Bonferroni correction was used if repeated *post hoc* tests were needed. A *P* value < 0.05 was considered significant. Only descriptive statistics are presented for the hemodynamic data.

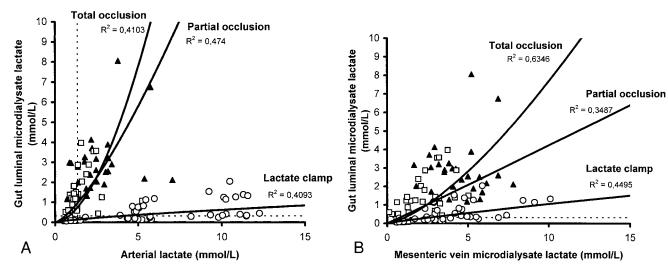

Fig. 3. Individual arterial (A) and mesenteric vein (B) lactate concentrations vs. intestinal luminal microdialysis lactate concentrations in nonischemic hyperlactatemia of lactate clamp (open circle) in the total (triangle) and partial (open rectangle) occlusion of the superior mesenteric artery. The horizontal dashed line indicates the upper normal limit of gut luminal lactate. The vertical dashed line shows the upper normal limit of arterial lactate. The exponential regression curve (least square method) is shown for each group.

#### Results

#### Experiment 1: Lactate Clamp

During the lactate clamp, target values were achieved and arterial lactate concentrations were stable (table 1).

High level of agreement was observed between the arterial blood microdialysate lactate and the arterial whole blood-lactate during the lactate clamp. The bias was 0.28 mM (95% limits of agreement, -0.63-1.20 mM; fig. 2). The arterial microdialysate lactate closely tracked the arterial whole-blood lactate concentration during the entire experiment, indicating high recovery (table 1). The *in vitro* recovery was 88% (range, 72-94%).

Hyperlactatemia without regional intestinal ischemia induced a small but consistent increase in the jejunal intraluminal lactate during the lactate clamp at both the

Table 2. Hemodynamics and Intestinal Tonometry of Ischemia and Reperfusion: Experiment 2

	Baseline	Ischemia			Reperfusion			Р
Time (min)	0	30	60	90	95	120	150	
Total occlusion of SMA								
CI (ml $\cdot$ kg <sup>-1</sup> $\cdot$ min <sup>-1</sup> )	104 (72–133)	185 (88–256)	112 (82–250)	91 (74–235)	93 (54–123)	95 (59–148)	98 (53–148)	
PCWP (mmHg)	8 (6–8)	4 (1–6)	4 (2–6)	3 (1–7)	3 (1–3)	2 (1–2)	2 (0–2)	
SAP <sub>mean</sub> (mmHg)	126 (108–141)	147 (125–159)	130 (122–141)	125 (110–133)	69 (52–92)	80 (77–95)	78 (61–95)	
Q <sub>sma</sub> (ml ⋅ kg <sup>−1</sup> ⋅ min <sup>−1</sup> )	15.2 (7.3–26.7)	_	_	_	12.0 (5.7–22.8)	12.2 (8.6–34.2)	20.1 (9.1–39.7)	
d(t-a)P <sub>CO2</sub> (mmHg)	14.4 (8.4–22.4)	55.7 (38.6-74.7)*	64.1 (39.2-89.4)	90.7 (39.6-109.1)		52.8 (42.7-83.9)	28.7 (13.3–46.3)	0.0001
Partial occlusion of SMA								
CI (ml $\cdot$ kg <sup>-1</sup> $\cdot$ min <sup>-1</sup> )	102 (81–158)	99 (68–203)	95 (68–193)	98 (70–165)	115 (82–153)	121 (83–131)	114 (87–132)	
PCWP (mmHg)	7 (7–8)	6 (4–7)	5 (5–7)	5 (4–6)	2 (1–5)	2 (1–3)	1 (0–3)	
SAP <sub>mean</sub> (mmHg)	119 (97–130)	125 (93-129)	123 (84–130)	120 (79–129)	101 (67–119)	97 (74–121)	91 (72–114)	
Q <sub>sma</sub>								
$(ml \cdot kg^{-1} \cdot min^{-1})$	14.5 (9.7-27.1)	3.1 (1.8–3.1)	2.7 (2.2-3.0)	2.6 (2.1–3.1)	18.1 (11.6-23.9)	17.6 (13.3-31.5)	16.4 (11.5-25.7)	
d(t-a)P <sub>CO2</sub> (mmHg)	9.7 (4.0–25.4)	40.4 (33.0-75.4)*	49.5 (20.4-88.6)	53.6 (29.1–85.4)	·	20.7 (8.8–33.0)	9.1 (4.0–20.6)	0.0001
Control								
CI (ml $\cdot$ kg <sup>-1</sup> $\cdot$ min <sup>-1</sup> )	92 (79–163)	84 (68–122)	91 (59–124)	81 (59–125)	84 (68–127)	89 (79–127)	94 (90–113)	
PCWP (mmHg)	7 (6–7)	6 (4–7)	4 (4–7)	4 (3–5)	3 (2–4)	2 (1–4)	2 (1–3)	
SAP <sub>mean</sub> (mmHg)	113 (104–129)	111 (101–126)	112 (104–125)	115 (97–123)	113 (101–123)	104 (89–123)	100 (83–122)	
Q <sub>sma</sub>	,	· · · ·	· · · · ·	( )	, ,	· · · ·	· · · ·	
$(ml \cdot kg^{-1} \cdot min^{-1})$	14.2 (9.1-22.9)	13.4 (9.3–22.2)	12.1 (8.4–24.2)	11.2 (8.1–20.8)	9.1 (7.7–15.0)	11.2 (5.6–13.3)	10.8 (5.2–13.1)	
d(t-a)P <sub>CO2</sub> (mmHg)	15.1 (8.4–26.3)		8.5 (1.0–25.5)	9.4 (5.8–28.5)		11.7 (2.5–24.7)	12.6 (-1.6-22.9)	0.29

CI = cardiac index; PCWP = pulmonary artery wedge pressure; SAP<sub>mean</sub> = mean arterial pressure;  $Q_{sma}$  = superior mesenteric artery flow; d(t-a)P<sub>CO2</sub> = tonometric arterial carbon dioxide gradient.

\* Significance for within group changes was tested with Friedman's test with Wilcoxon test as post hoc analysis.

1811

## TENHUNEN ET AL.

	Baseline	Ischemia			Reperfusion		Р
Time (min)	0	30	60	90	120	150	
Total occlusion of SMA							
Luminal microdialysis lactate (mm)	0.09 (0.06-0.17)	1.36 (1.15-2.37)*	2.09 (1.32-2.97)	2.37 (1.29-2.98)	3.80 (2.55-6.75)	3.11 (2.03-8.06)	0.0001
Gut wall lactate, superficial (mm)	1.21 (0.78–1.47)	2.20 (1.42–2.88)*	2.49 (1.65–3.45)	2.17 (1.67–3.89)	2.66 (1.51–4.44)	1.93 (1.25–3.51)	0.0011
Gut wall lactate, deeper (mm)	0.58 (0–0.87)	1.63 (1.07–2.69)*	2.44 (1.55–5.24)	2.55 (1.45–4.97)	1.99 (0.69–3.97)	1.32 (0.12–2.69)	0.0001
Mesenteric venous lactate (mм) Arterial plasma lactate	0.78 (0.56–1.25)	3.42 (2.72–4.94)*	5.52 (4.08–6.14)	5.64 (3.53–7.80)	4.41 (2.61–6.87)	2.95 (1.67–5.21)	0.0002
concentration (mм)	0.74 (0.55-1.12)	1.21 (0.71-2.11)*	2.44 (0.96-5.38)	1.66 (0.86-7.06)	2.70 (1.79-5.75)	2.85 (1.77-3.79)	0.0002
Partial occlusion of SMA	(**** )	(- /	(	(			
Luminal microdialysis lactate (mm)	0.09 (0.06-0.51)	0.63 (0.09-1.37)*	1.42 (0.10-2.88)	1.66 (0.07-3.97)	1.21 (0.05-3.57)	0.97 (0.06-2.4)	0.006
Gut wall lactate, superficial (mm)	1.08 (0.99-1.26)	2.00 (1.22-2.44)*	2.49 (1.79–2.79)	2.56 (1.61-3.42)	2.14 (0.83-2.58)	1.48 (0.62-2.58)	0.0004
Gut wall lactate, deeper (mm)	0.75 (0.06-1.09)	1.38 (0.01-2.43)*	1.84 (0.09–3.02)	1.79 (0.04-2.75)	0.85 (0.01-1.66)	0.71 (0.10-1.51)	0.006
Mesenteric venous lactate (mм)	0.77 (0.56–1.55)	2.20 (0.82–3.40)*	2.55 (1.19–4.28)	2.71 (0.62–5.03)	1.98 (0.32–3.21)	1.26 (0.13–3.27)	0.027
Arterial plasma lactate							
concentration (тм)	0.76 (0.63–1.22)	1.15 (0.75–2.59)	1.33 (0.67–2.03)	1.20 (0.56–2.33)	1.29 (0.61–2.81)	1.09 (0.60–5.25)	0.27
Control	0 10 (0 00 0 10)		0.40 (0.00, 0.00)				0.45
Luminal microdialysis lactate (mм)	0.10 (0.03–0.16)	0.10 (0.01–0.17)	0.10 (0.02–0.22)	0.08 (0.02–0.22)	0.07 (0.02–0.24)	0.06 (0.01–0.22)	0.15
Gut wall lactate, superficial (тм)	1.00 (0.87–1.13)	0.89 (0.84–1.19)	0.88 (0.80-1.22)	0.88 (0.84–1.14)	0.91 (0.80–1.22)	0.83 (0.73–1.28)	0.30
Gut wall lactate, deeper (тм)	0.80 (0.72–0.91)	0.78 (0.59–0.85)	0.69 (0.19–0.77)	0.65 (0.45–0.79)	0.68 (0.47–1.19)	0.69 (0.44–1.04)	0.34
Mesenteric venous lactate (тм)	0.78 (0.76–1.23)	0.75 (0.65–0.99)*	0.72 (0.64–0.90)	0.66 (0.59–0.80)	0.64 (0.54–1.02)	0.60 (0.46–1.13)	0.02
Arterial plasma lactate							
concentration (mм)	0.69 (0.61–1.00)	0.66 (0.61–1.05)	0.66 (0.62–1.13)	0.70 (0.54–0.92)	0.67 (0.51–10.9)	0.72 (0.51–1.53)	0.79

Table 3. Arterial Plasma and Regional Microdialysate Lactate in Gut Ischemia and Reperfusion: Experiment 2

\* Statistical significance of changes within the group was tested with Friedman's test and post hoc analysis with Wilcoxon test, P < 0.05.

lower and the higher level of the clamp (table 1). The upper normal limit of luminal microdialysate lactate was 0.32 mM (figs. 3A and 3B)

Microdialysate lactate concentrations of both the deeper and superficial layer of the intestinal wall increased during the lactate clamp. Lactate concentration in both layers followed the arterial and mesenteric venous lactate levels (table 1). The tonometric-arterial  $P_{CO_2}$  gradient remained low throughout the experiment, although a statistically significant increase during lactate infusion was detected (table 1). The lactate concentration in the mesenteric vein was constantly lower than in the artery during the two steps of the clamp (table 1). Two luminal lactate values are missing because of technical problems.

### Experiment 2: Gut Ischemia-Reperfusion

The onset of hypoperfusion during total and partial occlusion of superior mesenteric artery was reflected as an increase of the tonometric arterial  $P_{CO_2}$  difference (table 2). The  $P_{CO_2}$  gradient recovered during the reperfusion phase (table 2). The upper normal limit of the  $P_{CO_2}$  gradient was 26.6 mmHg. Venoarterial lactate difference over the intestinal bed increased from the baseline level of 0.10 mM (range, 0.05–0.16 mM) to 4.28 mM (range, 0.20–7.53 mM) and from 0.14 mM (range, -0.01–0.32 mM) to 1.9 mM (range, 0.39–4.90 mM) after 90 min of total and partial occlusion, respectively.

The upper normal limit of arterial lactate concentration was 1.35 mm. Arterial plasma lactate concentrations

increased over the upper normal limit during the total occlusion of the superior mesenteric artery, whereas in partial occlusion of the superior mesenteric artery, only a modest increase in arterial lactate was detected (table 3). The hemodynamic pattern of the different groups is shown in table 2.

Intestinal luminal microdialysate lactate increased from low baseline levels to > 10-fold after 30 min of total occlusion of the superior mesenteric artery and > fivefold after 30 min of partial occlusion. After 30 min of ischemia, the luminal lactate concentration was higher in the total occlusion of the superior mesenteric artery than in the partial occlusion (table 3). The difference between the total and partial occlusion groups disappeared later during the ischemia, but after the release of the occlusion there was a further increase in the luminal lactate in the total-occlusion group, whereas in the partial occlusion group it decreased during reperfusion. Luminal lactate remained at stable and low levels in the control group throughout the experiment (table 3).

The pattern of luminal microdialysate lactate and tonometric-arterial  $P_{CO_2}$  gradient was different during ischemia and reperfusion in both total and partial occlusion of the superior mesenteric artery. Parallel changes were observed only during total occlusion (fig. 4).

## Discussion

Intestinal luminal microdialysis has not been used previously to evaluate intestinal mucosal lactate release. The

Fig. 4. The individual comparison of tonometric-arterial P<sub>CO2</sub> gradient and jejunal luminal microdialysate lactate. (Upper) Total (left) and partial (right) occlusion of the superior mesenteric artery at baseline with three consecutive samples during 90 min of ischemia. (Lower) Total (left) and partial (right) occlusion, reperfusion phase, the last ischemic sample with the two consecutive samples during 60 min of reperfusion. The upper normal limits of P<sub>CO2</sub> gradient (vertical dashed line) and luminal lactate (horizontal dashed line) are shown.

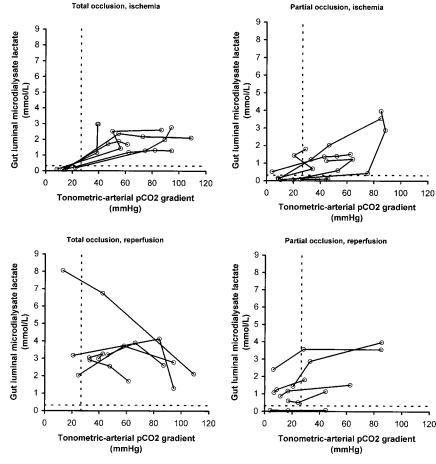

main finding of this study was the consistent early increase of intestinal luminal microdialysate lactate both in partial and total occlusion of the superior mesenteric artery. Systemic nonischemic hyperlactatemia increased intestinal luminal lactate only at very high arterial lactate levels.

The recovery rate of lactate for the microdialysis capillary we used was high as tested in vivo in the arterial blood stream (table 1). The apparent higher concentration of lactate in the dialysate compared with the surrounding whole blood may be because microdialysate reflects the plasma concentration rather than the concentration in the whole blood. The whole-blood lactate concentrations are lower than the corresponding plasma concentrations when measured by the L-lactate-oxidasebased method. In vitro recovery is less informative than the *in vivo* calibration with clamp or other methods.<sup>21</sup> Nevertheless, 88% of in vitro recovery together with the arterial clamp results indicate high yield of the capillary. The agreement with the arterial whole-blood lactate was

good, although the limits of agreement were wider for the higher level of the clamp.

Intestinal lactate production may develop as a consequence of low systemic blood flow or low regional blood flow despite normal systemic hemodynamics.<sup>22</sup> In the clinical setting, when gut perfusion is inadequate, systemic arterial hyperlactatemia may be present. Depending on the overall hemodynamic state and liver function, systemic lactate concentration may vary widely.<sup>23-26</sup> In our experiment, gut luminal microdialysis revealed intestinal hypoperfusion when systemic signs of inadequate perfusion were still absent and arterial lactate levels were normal or marginally increased (figs. 3A and 3B). It may also help to evaluate the source of hyperlactatemia. Although luminal lactate increased slightly during the highest arterial blood lactate concentrations during nonischemic hyperlactatemia (fig. 3A), the increase was within the variability of the method (fig. 2). Accordingly, systemic hyperlactatemia does not confound the detection of intestinal ischemia unless very severe.

Assessment of tissue perfusion or oxygenation using tonometry may be confounded by a decrease in aerobic carbon dioxide production concomitantly with decreasing oxygen delivery to tissues, flow dependence of tissue  $P_{CO_2}$ ,<sup>27,28</sup> and the Haldane effect,<sup>29</sup> which all render tissue  $P_{CO_2}$  a complex parameter as a marker of tissue oxygenation. Therefore, intestinal luminal lactate measurement can provide complementary information about the metabolic state of the intestinal wall. The different patterns of jejunal tonometric-arterial  $P_{CO_2}$  gradient and jejunal luminal microdialysate lactate during both ischemia and reperfusion (fig. 4) suggest that the two variables reflect different aspects of perfusion and metabolism.

The further increase in luminal lactate during reperfusion after total occlusion of the superior mesenteric artery and sustained higher level of lactate during reperfusion in the partial-occlusion group may indicate that luminal lactate is a marker of continuing cellular dysfunction associated with reperfusion (table 3 and fig. 4). Alternatively, washout of lactate from the intestinal lumen may be slow or the breakdown of the mucosal barrier may lead to a leakage of lactate from the tissue or the venous blood.

The lactate concentrations in the luminal microdialysate cannot be directly extrapolated to absolute luminal concentrations of lactate. Nevertheless, the good recovery of lactate in the blood stream and the high concentrations of lactate observed during gut ischemia suggest a marked increase in luminal lactate during hypoperfusion. To perform quantitative luminal lactate measurements, the *in vivo* calibration described by Lönnroth *et al.*<sup>21</sup> should be used. Because this requires adding known concentrations of the substrate of interest to the dialysate and zero point of substrate flux extrapolation by linear regression, it is not feasible in the non-steadystate conditions such as an acute ischemia-reperfusion experiment.

Intestinal wall microdialysate and arterial blood lactate concentrations have been shown to increase during experimental endotoxemia.<sup>30</sup> It is possible that gut luminal lactate also increases in sepsis or endotoxemia if mucosal dysoxia appears. High levels of intestinal wall microdialysate lactate can be achieved without regional intestinal ischemia, as demonstrated in the present study. In contrast, gut luminal microdialysate lactate is not confounded by systemic hyperlactatemia without intestinal ischemia, unless severe. In addition, it offers a relatively noninvasive approach with a potential for clinical application. Hence, the applicability of the method in sepsis

needs further evaluation. Luminal lactate release in experimental gut ischemia has been described previously using a segmental perfusion technique.<sup>31</sup> Because this requires occlusion of a segment of intestine, the method may further interfere with the local perfusion of the gut wall and is unlikely to be applicable clinically.<sup>32</sup> In contrast, microdialysis can be combined with gastrointestinal tonometry and provide independent additional information about perfusion when placed in the gut, *e.g.*, endoscopically.

In conclusion, gut luminal microdialysis can reveal ischemia-induced gut lactate production. The measurement of lactate from the gut lumen is not confounded by systemic hyperlactatemia, unless severe. Gut luminal microdialysis has a potential for clinical application as a method for the assessment of intestinal hypoperfusion and dysoxia.

## References

1. Kaihara S, Rutherford RB, Schwentker EP, Wagner HN Jr: Distribution of cardiac output in experimental hemorrhagic shock in dogs. J Appl Physiol 1969; 27:218-22

2. Schlichtig R, Kramer DJ, Pinsky MR: Flow redistribution during progressive hemorrhage is a determinant of critical  $O_2$  delivery. J Appl Physiol 1991; 70:169–78

3. Tamion F, Richard V, Lyoumi S, Daveau M, Bonmarchand G, Leroy J, Thuillez C, Lebreton JP: Gut ischemia and mesenteric synthesis of inflammatory cytokines after hemorrhagic or endotoxic shock. Am J Physiol 1997; 273:G314-21

4. Landow L, Andersen LW: Splanchnic ischaemia and its role in multiple organ failure. Acta Anaesthesiol Scand 1994; 38:626-39

5. Bohlen HG: Intestinal tissue  $PO_2$  and microvascular responses during glucose exposure. Am J Physiol 1980; 238:H164-71

6. Kampp M, Lundgren O, Nilsson NJ: Extravascular short-circuiting of oxygen indicating countercurrent exchange in the intestinal villi of the cat. Experientia 1967; 23:197-8

7. Kampp M, Lundgren O, Nilsson NJ: Extravascular shunting of oxygen in the small intestine of the cat. Acta Physiol Scand 1968; 72:396-403

8. Jodal M, Lundgren O: Plasma skimming in the intestinal tract. Acta Physiol Scand 1970; 80:50-60

9. Antonsson JB, Boyle CC 3d, Kruithoff KL, Wang HL, Sacristan E, Rothschild HR, Fink MP: Validation of tonometric measurement of gut intramural pH during endotoxemia and mesenteric occlusion in pigs. Am J Physiol 1990; 259:G519-23

10. Schlichting E, Lyberg T: Monitoring of tissue oxygenation in shock: An experimental study in pigs. Crit Care Med 1995; 23:1703-10

11. Mythen MG, Webb AR: Perioperative plasma volume expansion reduces the incidence of gut mucosal hypoperfusion during cardiac surgery. Arch Surg 1995; 130:423-429

12. Parviainen I, Ruokonen E, Takala J: Dobutamine-induced dissociation between changes in splanchnic blood flow and gastric intramucosal pH after cardiac surgery . Br J Anaesth 1995; 74:277-82

13. Uusaro A, Ruokonen E, Takala J: Gastric mucosal pH does not

reflect changes in splanchnic blood flow after cardiac surgery. Br J Anaesth 1995; 74:149-54

14. Uusaro A, Ruokonen E, Takala J: Splanchnic oxygen transport after cardiac surgery: Evidence for inadequate tissue perfusion after stabilization of hemodynamics. Intensive Care Med 1996; 22:26-33

15. Revelly JP, Ayuse T, Brienza N, Fessler HE, Robotham JL: Endotoxic shock alters distribution of blood flow within the intestinal wall. Crit Care Med 1996; 24:1345–51

16. VanderMeer TJ, Wang H, Fink MP: Endotoxemia causes ileal mucosal acidosis in the absence of mucosal hypoxia in a normodynamic porcine model of septic shock. Crit Care Med 1995; 23:1217-26

17. Pargger H, Staender S, Studer W, Schellscheidt O, Mihatsch MJ, Scheidegger D, Skarvan K: Occlusive mesenteric ischemia and its effects on jejunal intramucosal pH, mesenteric oxygen consumption and oxygen tensions from surfaces of the jejunum in anaesthetized pigs. Intensive Care Med 1997; 23:91-99

18. Tenhunen JJ, Kosunen H, Juvonen P, Heino A, Koski EM, Merasto ME, Takala J, Alhava E, Tuomisto L: Intestinal mucosal microdialysis: Histamine release in splanchnic ischemia/reperfusion injury in piglets. Inflamm Res 1996; 45(Suppl 1):S52-3

19. Schlichtig R, Mehta N, Gayowski TJ: Tissue-arterial PCO2 difference is a better marker of ischemia than intramural pH (pHi) or arterial pH-pHi difference. J Crit Care 1996; 11:51-6

20. Bland JM, Altman DG: Statistical methods for assessing agreement between two methods of clinical measurement. Lancet 1986; 1:307-10

21. Lönnroth P, Jansson PA, Smith U: A microdialysis method allowing characterization of intercellular water space in humans. Am J Physiol 1987; 253:E228-31

22. Fink MP, Cohn SM, Lee PC, Rothschild HR, Deniz YF, Wang H, Fiddian-Green RG: Effect of lipopolysaccharide on intestinal intramucosal hydrogen ion concentration in pigs: Evidence of gut ischemia in a normodynamic model of septic shock. Crit Care Med 1989; 17:641-6

23. Gutierrez G, Clark C, Brown SD, Price K, Ortiz L, Nelson C: Effect of dobutamine on oxygen consumption and gastric mucosal pH in septic patients. Am J Respir Crit Care Med 1994; 150:324-9

24. Jonas J, Schwarz S, Alebrahim Dehkordy A: Behavior of the lactate level in occlusion and reperfusion of the right superior mesenteric artery: An animal experiment study. Langenbecks Arch Chir 1996; 381:1-6

25. Perret C, Poli S, Enrico JF: Lactic acidosis and liver damage. Helv Med Acta 1970; 35:377-405

26. Perret C, Enrico JF: Lactic acid in shock and liver failure, Lactate: Physiologic, Methodologic and Pathologic Approach. Edited by Moret PR, Weber J. New York, Springer-Verlag, 1980, pp 153-62

27. Vallet B: Regional capnometry, Yearbook of Intensive Care and Emergency Medicine. Edited by Vincent J-L. Berlin, Springer-Verlag, 1996, pp 669–76

28. Cain SM, Chapler CK: Oxygen extraction by canine hindlimb during hypoxic hypoxia. J Appl Physiol 1979; 46:1023-8

29. Teboul JL, Michard F, Richard C: Critical analysis of venoarterial CO2 gradient as a marker of tissue hypoxia, Yearbook of Intensive Care and Emergency Medicine. Edited by Vincent J-L. Berlin, Springer-Verlag, 1996, pp 296–307

30. Oldner A, Goiny M, Ungerstedt U, Sollevi A: Splanchnic homeostasis during endotoxin challenge in the pig as assessed by microdialysis and tonometry. Shock 1996; 6:188-93

31. Ljungdahl M, Rasmussen I, Raab Y, Hillered L, Haglund U: Small intestinal mucosal pH and lactate production during experimental ischemia-reperfusion and fecal peritonitis in pigs. Shock 1997; 7:131-8

32. Knutson L, Odlind B, Hallgren R: A new technique for segmental jejunal perfusion in man. Am J Gastroenterol 1989; 84:1278-84